



□□□□ 1MCP/IP □□□2MCP□PIP □□□3MCP □□□□□□□□

□ 2□□□□□□ XP

Image



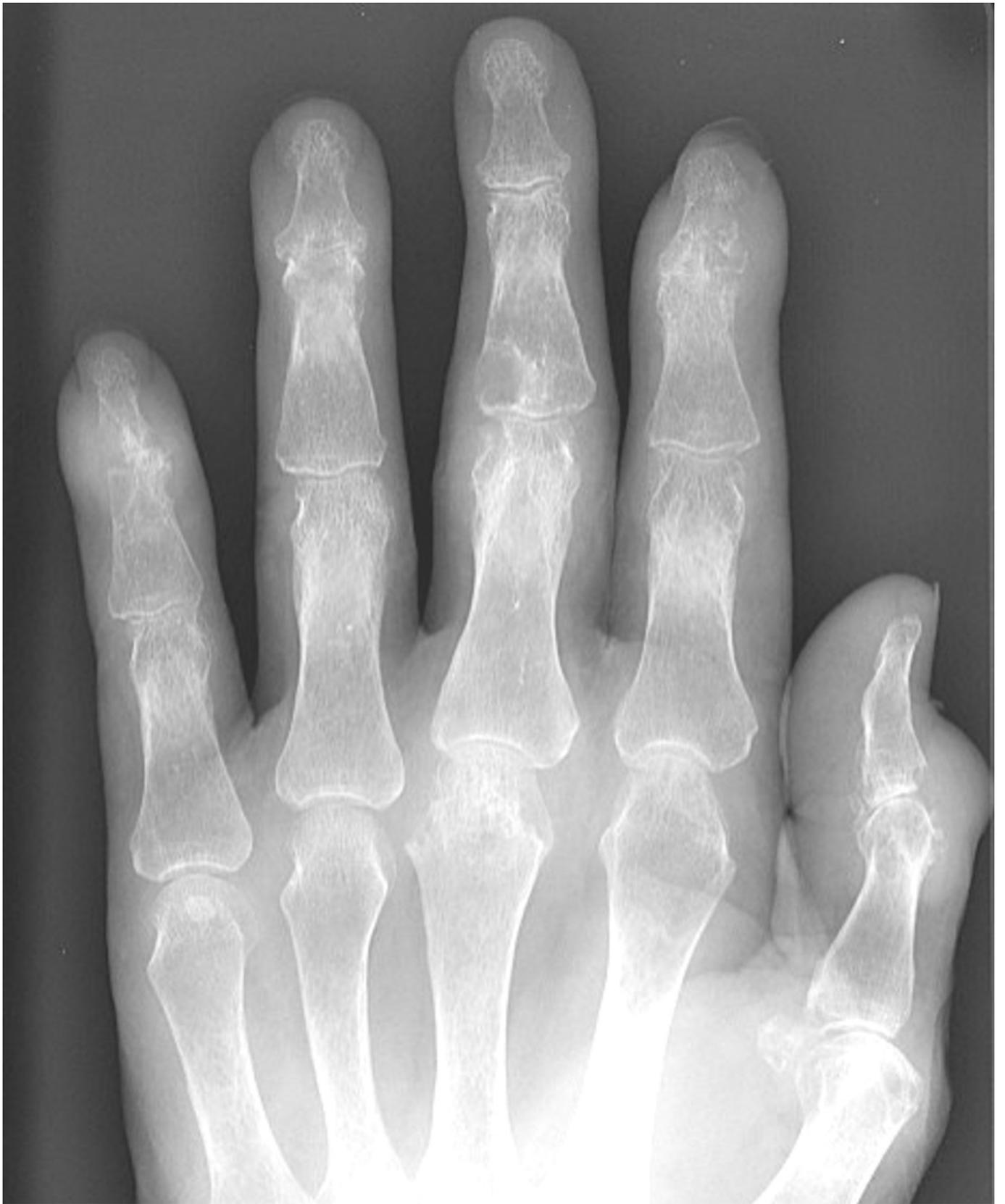

Figure 3 Anteroposterior (AP) radiograph of the hand and wrist showing a distal radius fracture with an "overhanging edge" at the distal radius.

CTX00042JG0002
2024年10月

〇〇〇〇〇〇〇〇 〇〇〇〇〇〇〇〇
〇〇〇〇〇〇

〇〇〇〇〇〇〇〇〇〇〇〇〇〇〇〇〇〇

〇〇〇〇〇〇

Source URL: https://www.pro.novartis.com/jp-ja/support/lecture/joint_finding/case010